

Effect of Lactobacillus sp. probiotics on intestinal histology

by Muhammad Nur Hidayat

Submission date: 17-Jan-2022 09:21PM (UTC+0700)

Submission ID: 1743002325

File name: tobacillus_sp._probiotics_on_intestinal_histology-JITAA_2018.pdf (246.94K)

Word count: 4848

Character count: 24652

5

See discussions, stats, and author profiles for this publication at: <https://www.researchgate.net/publication/329570752>

Effect of Lactobacillus sp. Probiotics on intestinal histology, Escherichia coli in excreta and broiler performance

Article in *Journal of the Indonesian Tropical Animal Agriculture* · December 2018

DOI: 10.14710/jitaa.43.4.445-452

CITATIONS

2

READS

534

4 authors, including:



Muhammad Nur Hidayat
Universitas Islam Negeri Alauddin

16 PUBLICATIONS 6 CITATIONS

[SEE PROFILE](#)



Ratmawati Malaka
Universitas Hasanuddin

111 PUBLICATIONS 135 CITATIONS

[SEE PROFILE](#)



Wempie Pakiding
Universitas Hasanuddin

6 PUBLICATIONS 6 CITATIONS

[SEE PROFILE](#)

Some of the authors of this publication are also working on these related projects:



Bacterial Exopolysaccharide production [View project](#)



PKW Kecamatan Bontoharu Kabupaten Kepulauan Selayar [View project](#)

Effect of *Lactobacillus* sp. probiotics on intestinal histology, *Escherichia coli* in excreta and broiler performance

M.N. Hidayat¹, R. Malaka^{2,*}, L. Agustina² and W. Pakiding²

¹Faculty of Science and Technology, Alauddin State Islamic University of Makassar,
Gowa 92113, South Sulawesi - Indonesia

²Faculty of Animal Science, Hasanuddin University, Makassar 90245,
South Sulawesi - Indonesia

*Corresponding E-mail: malaka_ag39@yahoo.co.id

Received March 28, 2018; Accepted April 15, 2018

ABSTRAK

Penelitian dilakukan untuk mengetahui pengaruh *Lactobacillus* sp. terhadap penam²³n histologi usus halus, jumlah bakteri *Escherichia coli* pada kinerja ayam broiler. Penelitian ini menggunakan rancangan acak lengkap yang terdiri dari 4 perlakuan dengan 5 ulangan, masing-masing ulangan menggunakan 16 ekor ayam broiler. Penelitian ini menggunakan probiotik *Lactobacillus* sp. 5,8 x 10⁷ CFU/mL dicampur dalam air minum dan juga diberi konsentrat komersial secara *ad libitum*. Hasil penelitian menunjukkan bahwa perlakuan²⁴ berpengaruh nyata ($P < 0,05$) terhadap pertambahan berat badan, konversi ransum, dan berat akhir. Tidak ada perbedaan yang nyata antara konsumsi ransum dengan dosis *Lactobacillus* sp. 0 cc/hari, 1 cc/hari, 3 cc/hari, dan 5 cc/hari. Secara umum, perawatan probiotik 1, 3, dan 5 ml / hari *Lactobacillus* sp. lebih baik pada tinggi vili, luas permukaan vili, berat badan, berat akhir, dan konversi pakan dibandingkan dengan kontrol. Perawatan dosis 3 ml/d (1.7 x 10⁸ CFU) adalah dosis terbaik dalam memberikan respon optimal terhadap histologi usus kecil, dan kinerja ayam pedaging. Perawatan 5 mL/hari memiliki jumlah *Escherichia coli* terendah dalam kotoran ayam pedaging. Disimpulkan bahwa *Lactobacillus* sp. dapat digunakan sebagai satu kandidat probiotik untuk ayam pedaging.

Kata kunci: Broiler, *Escherichia coli*, Histologi usus kecil, *Lactobacillus*, Probiotik

24

ABSTRACT

The study was conducted to determine the effect of *Lactobacillus* sp. in intestinal histology, total amount of *Esche*²⁵*ria coli* in broiler chicken excreta and broiler performance. Research has been conducted using a completely randomized design with 4 treatments and 5 replications utilize 15 chickens. *Lactobacillus* sp. 5.8 x 10⁷ CFU/mL was mixed in drinking water and also feed commercial concentrates together *ad libitum*. The results showed that treatment had significant effect ($P < 0.05$) on weight gain, ration conversion, and final weight. There was no difference ($P > 0.05$) ration consumption on doses of *Lactobacillus* sp. treatment 0 mL/days, 1 mL/days, 3 mL/days, and 5 mL/days. In general, the probiotic treatments of 1, 3, and 5 mL/days of *lactobacillus* sp. were better at villus height, villus surface area, weight gain, final weight, and feed conversion compared to control. Treatment a dose of 3 mL / d (1.7 x 10⁸ CFU) is the best dose in providing optimal response to histology of the small intestine, and broiler performance. Treatment 5 mL/days has the lowest amount of *Escherichia coli* in manure of broiler. In conclusion, *Lactobacillus* sp. can be used as one candidate probiotic for broiler.

Keywords: Broiler, *Escherichia coli*, histology of small intestine, *Lactobacillus*, Probiotics

INTRODUCTION

Feed additives have an important role in the maintenance of broiler because it can contribute in producing good growth performance. Antibiotics is one of the feed additives that have long been used in the poultry industry to increase livestock productivity. However, lately, the use of antibiotics has become a serious concern for consumers related to food safety aspects. Because antibiotics may contribute to the emergence of some antibiotic-resistant pathogens and the presence of residues in livestock products. Therefore, several attempts have been made by scientists to look for other alternatives to reduce the use of antibiotics in poultry.

Utilization of microbes that are beneficial in the digestive tract of poultry is one alternative feed additive that continues to be developed to reduce the use of antibiotics. The microbial group is termed a probiotic. The group of lactic acid bacteria (LAB) is a group of microbes that are much studied its use as a probiotic, because it is considered relatively safe. LAB have an important role in environmental, food and clinical microbiology. The bacterium is a normal microflora of the human digestive tract and livestock (Bhardwaj *et al.*, 2011). Therefore LAB is one of the important microbial groups in the poultry digestive system (Musikasang *et al.*, 2009).

Probiotics for livestock are generally developed to improve performance, health, and productivity performance. This can be achieved because probiotics can affect intestinal microbial populations, and intestinal morphology (Sugiharto, 2016). Probiotics work in the gastrointestinal tract by strengthening the function of intestinal mucosa against harmful substances. For example, enterotoxigenic produced by *Escherichia coli*, can result in considerable economic losses in poultry production (Kumar *et al.*, 2004; Alonso *et al.*, 2011). The results of the study of the addition of probiotics in the ration showed improved performance and ration efficiency in broiler (Awad *et al.*, 2008). Probiotics have been shown to increase villi jejunum and villi ileum (Chichlowski *et al.*, 2007; Samli *et al.*, 2007). The effects of probiotics on livestock and humans depend on strains, dosage, time use and availability of strains (Maassen *et al.*, 2000; Isolauri *et al.*, 2001).

Lactobacillus sp. is a lactic acid bacterium that is potentially developed as a probiotic

candidate, because it has a high ability to stick to and grow in the intestinal epithelium of day old chick (DOC) (Fuller, 2008). However, this property cannot be generalized to all strains of probiotics because each strain has a specific effect. Therefore, research is needed to confirm the benefits of each lactic acid bacteria as a probiotic candidate. The purpose of this study was to determine the effect of *Lactobacillus* sp. in the histology of the small intestine, the amount of *Escherichia coli* in the stools and performance appearance of broiler chickens.

MATERIALS AND METHODS

Research procedure

A total of 80 strains of DOC broiler Cobb 500 were placed randomly in the experimental unit using a completely randomized design. There are 4 treatments consisting of 5 replications, each replication containing 16 DOC broiler. Probiotics used as a treatment contain *Lactobacillus* sp (5.8 x 10⁷CFU) was isolated from broiler manure. Probiotic treatment dose consisted of P1 (0 mL/d), P2 (1 mL/d), P3 (3 mL/d), and P4 (5 mL/d). Probiotic treatment is given for 35 days through drinking water. Ration and drinking water are given ad-libitum. The composition of starter and finisher rations is presented in Table 1.

Samples of Intestinal Tissue

Intestine samples from 20 broiler chickens were used in this study. Each part of the intestine was cut along 2 centimeters per section (duodenum, jejunum, and ileum), and each part of the small intestine is inserted into 10% formalin buffer. The small intestine surface (duodenum, jejunum, and ileum) of about 2 mm is then fed into formaldehyde for dehydration, and then fed into xylol for one hour for fixation, then coated with paraffin (infiltrating process). After the tissue hardens, the tissue is then cut with a thickness of 3-4 µm. Pieces were affixed to the glass object, then given paraffin and rehydration. Finally, the preparations on the glass of the object in the glue then covered with a glass cover for microscopic observation.

The villus height and surface area of the villus of duodenum, jejunum, and ileum were measured using a light microscope (objective magnification 0 times) and micrometer video (Zeiss AxioCam Erc 5s) in 10 fields of view on each preparation. The surface area of the villi is calculated according to the method Iji *et al.*

Table 1. Ingredients and Chemical Composition of Basal Ration (%)

Ingredient	Basal Ration	
	Starter	Finisher
37 Yellow corn	53	60
Rice bran	6	5
Soy meal	28	21.2
Meat and Bone Meal	8	8.3
vegetable oil	3	3.3
CaCO ₃	0.80	1
Dicalcium phosphate	0.3	0.2
DL-Methionin	0.1	0.2
L-Lysin	0.3	0.5
Vitamix ^a	0.5	0.3
Calculated composition		
Crude protein	22.75	20.11
Energy Metabolism (kcal/kg)	3030	3105
Fat	6.7	6.9
Crude fiber	3.6	3.3
Phosphor	0.79	0.71
Calcium	1.43	1.43
Lysine	1.17	1.00
Methionine	0.35	0.32

^a Each one kilogram contains Vitamin A 4000,000 IU, Vitamin D3 800,000 IU, Vitamin E 4,500 mg, Vit K3 450 mg, Vitamin B1 450 mg, Vitamin B2 1,350 mg, Viamint B6 480 mg, Vit B12 6 mg, Ca-dP 2,400 mg, As folate 270 mg, Nicotinic acid 7,200 mg, choline chloride 28,000 mg, DL-Met 28,000 mg, L-Lys 50,000 mg, Fe 8,500 mg, Cu 700 mg, Mg 18,500 mg, Zn 14,000 mg, Co 50 mg, I 70 mg, Se 35 mg, and antioxidants.

(2001).

Enumeration of *Escherichia coli*

Eosin Methylene Blue Agar (EMBA) 13.5 grams dissolved in 360 mL of aquades in Erlenmeyer. Buffer Pepton Water (BPW), 6.4 grams dissolved in 320 mL of aquades in Erlenmeyer, furthermore homogenized with a magnetic stirrer, and sterilized in the autoclave for 15 minutes at 121°C. The EMBA and BPW medium was cooled to a temperature of about 40-45°C, then pour into a 15 mL petri dish. While the media BPW in pour into the reaction tube each 10 mL.

One gram of broiler excreta sample was weighed from each treatment (P1, P2, P3, and

P4), then feed into the test tube and add 10 mL BPW. Then homogenized with a stomacher to obtain a 10⁻¹ dilution. Broiler stool samples from each treatment (P1, P2, P3, and P4) were diluted to 10⁻⁸ time dilution.

The number of colonies of *Escherichia coli* bacteria was calculated on the last three dilutions, i.e. 10⁻⁶, 10⁻⁷, 10⁻⁸ in duplicate. One mL of the sample was placed in a petri dish, and then poured into sterile EMBA medium, incubated at 37°C for 18-24 hours. The amount of *E. coli* was calculated on the basis of colonies growing from 30-300.

Broiler Performance Evaluation

Feed intake and body weight gain was measured every week, while the final body weight

1 was measured at the end of the study (35 day-old chicks). Feed⁵⁷ conversion is calculated based on the ratio of feed consumption and body weight gain.

21 Statistic analysis

All data collected were subjected to analysis using one way ANOVA procedure of SPSS (SPSS version 21). The ef⁴¹ of treatment difference will compared using Duncan's multiple area tests at 5% level (P <0.05).

RESULTS AND DISCUSSION

Intestinal Histomorphology

The results showed no significantly different between control (P1) and probiotic treatment (P2, P3, and P4) at height and surface area of villus of duodenum. Duodenum villus height was lowest in P1 (1.652 mm) and the largest are in P4 (1.698 mm). The value of the villus surface area was lowest in duodenum at P1 (0.29 mm) and the largest in treatment P3 and P4 (0.34 mm).

The villus height in jejunum showed a difference (P<0.05) between control (P1) and probiotic treatment (P3 and P4). Height of villus was smallest villus in the jejunum at P1 (1.354 mm) and the largest in treatment P4 (1.493 mm).

Similarly, the surface area of villus in jejunum showed a difference (P<0.05) between control (P1) and probiotic treatment (P3 and P4). The value of the villus surface area was lowest in jejunum at P1 (0.23 mm) and the largest in treatment P3 (0.29 mm).

Furthermore, the height of villus in ileum showed a difference (P<0.05) between control (P) with probiotic treatment (P3 and P4). Villus height was smallest in the ileum at P1 (0.64 mm) and the largest in treatment P3 (0.76 mm). Similarly, the surface area of villus in ileum showed a difference (P<0.05) between control (P1) and probiotic treatment (P3). The value of the villus surface area was lowest in ileum at P1 (0.11 mm) and the largest in treatment P3 (0.19 mm). The data of the research results are presented in Table 2. According to the study by Yu *et al.* (2007) that ileum villus height of 6 week-old broiler by supplementation of *Lactobacillus reuteri* was $759 \pm 209 \mu\text{m}$ ($0.795 \pm 0.209 \text{ mm}$). While in 35 day-old chick in this st¹⁰ have $0.76 \pm 0.05 \text{ mm}$ of height of villus. The intestinal epithelium of villus acts as a natural barrier against pathogenic bacteria and toxic substances that are present in the intestinal lumen (Pelicano *et al.*, 2005), so that changes in the height of the villus are important in improving the performance

Table 2. The Histological Structure of the Broiler's Age of 35 Days

The small intestine	Treatment				P-value
	P1	P2	P3	P4	
Duodenum					
Villus height (mm)	1.652 ± 0.03	1.674 ± 0.02	1.695 ± 0.03	1.698 ± 0.02	0.20
Villus surface area (mm ²)	0.29 ± 0.10	0.33 ± 0.08	0.34 ± 0.13	0.34 ± 0.05	0.35
Jejunum					
Villus height (mm)	1.354 ± 0.17 ^a	1.405 ± 0.12 ^{ab}	1.460 ± 0.10 ^b	1.493 ± 0.15 ^b	0.02
Villus surface area (mm ²)	0.23 ± 0.03 ^a	0.25 ± 0.02 ^{ab}	0.29 ± 0.02 ^b	0.28 ± 0.02 ^b	0.01
44 Ileum					
Villus height (mm)	0.64 ± 0.03 ^a	0.65 ± 0.01 ^a	0.76 ± 0.05 ^b	0.74 ± 0.01 ^b	0.00
Villus surface area (mm ²)	0.11 ± 0.05 ^a	0.12 ± 0.01 ^{ab}	0.19 ± 0.06 ^c	0.16 ± 0.02 ^{ab}	0.01

6 a,b,c Mean value on the same row with different superscripts shows significant differences (P <0.05)

of broiler chickens.

Probiotic treatments (P2, P3, and P4) tend to have longer villus and wider surfaces in all parts of the small intestine (duodenum, jejunum, and ileum) compared with treatment of P1 (control). The mean villus height in the duodenum is longer than in the jejunum and ileum at all treatments (P1, P2, P3, and P4). Likewise, the area of the villus in the duodenum is wider than in the jejunum and ileum in all treatments. The results of this study are in line with previous studies by (Chichlowski *et al.*, 2007; Samli *et al.*, 2007) with *Enterococcus* probiotic treatment given in broiler ration can increase the height of villus in jejunum and ileum.

The digestive tract is considered to be the most limiting factor in broiler performance. Therefore, the digestive tract health condition is an important part must be maintained because it has an important role in the process of digestion and absorption. There is a strong correlation between histological characteristics of intestinal villus to body weight in poultry (Awad *et al.*, 2006). The amount of nutrient absorption will be great if the surface area of the villus is wider (Johnson and Gee, 1986). the height of the villus (Adibmoradi *et al.*, 2006) and the surface area of the villus (Caspary, 1992; Awad *et al.*, 2006). The density and size of villus in the small intestine is the best measurement to show the rate of absorption change in the villus surface area (Ferrer *et al.*, 1995). This is due to the association with poultry absorption capacity (Silva *et al.*, 2007).

Population *Escherichia coli* in Broiler Excreta

The results showed treatment significantly ($P < 0.05$) to the amount of *Escherichia coli* in broiler feces. There is a significantly different ($P < 0.05$) in the number of *Escherichia coli* in treatment P1, P2, and P3 with P4 treatment. The total number count of *Escherichia coli* was largest at treatment P1 (Log 7.65 CFU/g) and lowest on treatment P4 (log 7.08 CFU/g). The data of the research results are presented in Figure 1. *Escherichia coli* is a member of the normal microbiota in poultry intestine (Coura *et al.*, 2017). But if this bacterial population is too high in intestine it can become pathogenic.

Among the pathogenic bacteria that can grow and attach to the surface of the intestinal villi is *Escherichia coli* (Edelman *et al.*, 2003). The results of this study showed that the administration of *Lactobacillus* sp. (P2, P3, and P4) tended to reduce the number of *Escherichia coli* population in broiler feces compared to P1 (control). The results of this study are in line with research (Hassan *et al.*, 2014) that birds feed tested Probiotic (*Enterococcus faecium*, *Bacillus subtilis*, dan *Saccharomyces cerevisiae*) supplemented diet had significant less *Escherichia coli* population in the intestine compared to the control birds.

The ability of *Lactobacillus* sp. to decrease *Escherichia coli* will provide benefits for the condition of the digestive tract. Lactic Acid Bacteria (BAL) is a class of beneficial microorganisms with non-toxic properties to its host and capable of producing antimicrobial

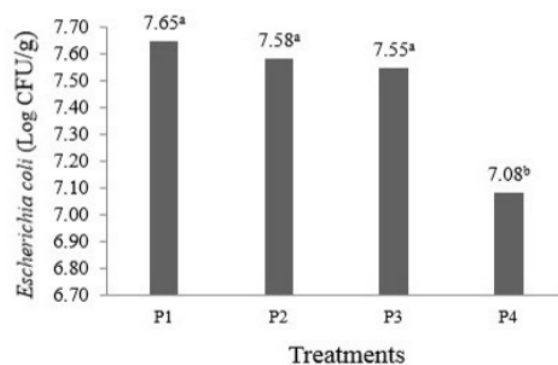

Figure 1. Number of *Escherichia coli* (Log CFU/g) in Broiler Feces Age of 35 Days. ^{a,b}Mean value with different superscripts shows significant differences ($P < 0.05$).

compounds that can kill pathogenic bacteria (Klaenhammer *et al.*, 2005). Antimicrobial compounds produced by BAL (*Lactobacillus*) such as, organic acids, hydrogen peroxide, diacetyl and bacteriocin (Abdelbasset and Djamila, 2008). They are a major part of the LAB group (including *Lactobacillus*, *Lactococcus*, *Enterococcus*, *Oenococcus*, *Pediococcus*, *Streptococcus* and *Leuconostoc* species) that can convert hexose sugars to lactic acid thus producing an acid environment which inhibits the growth of several species of harmful bacteria (Makarova *et al.*, 2006).

The balance of microflora between pathogens and beneficial must be maintained, one of them with the provision of probiotics (Sugiharto *et al.*, 2017a; Sugiharto *et al.*, 2017b). According to (Fuller, 1989) probiotics is a living microorganism that serves as an additive that gives the beneficial effect of its host by improving the balance of bacteria in the intestine. Furthermore (Dalloul *et al.*, 2003; Vilà *et al.*, 2009; Mountzouris *et al.*, 2010; Yafar *et al.*, 2009; Hassan *et al.*, 2014) stated that probiotics can maintain useful intestinal microflora, increase resistance to enteric pathogens such as *Escherichia coli*, *Salmonella* and *Campylobacter* species, produce a healthy gastrointestinal environment and better bowel function.

Growth Performance

The result showed that the treatment significant effect ($P < 0.05$) on body weight gain, feed conversion, and final body weight. There was no difference feed consumption on treatment P1, P2, P3, and P4. The treatment P3 (2.370 g) was highest on feed intake and lowest on treatment P2 (2,308 g). The weight gain, final body weight, and

feed conversion were significantly different ($P < 0.05$) between treatments. Body weight gain and final body weight in the treatment of P2, P3, and P4 was higher than P1 (control). Body weight gain and final body weight was highest on treatment P3 (40.43 g and 1,467 g) and lowest on treatment P1 (36.94 g and 1,330 g). Feed conversion in treatment P2, P3, and P4 lower than P1 (control). The feed conversion was highest in treatment P1 (1.82) and lowest in treatment P3 (1.67). The data of the research results are presented in Table 3. Probiotic treatment in this study was not significantly different on feed intake. The feed intake on probiotic treatments (P2, P3, and P4), tends to increase as the treatment dose increases. This may be because the feed used have the same ingredients and nutritional composition. The results of this study was accordance with the statement (Willis *et al.*, 2007), that the provision of probiotics does not affect the feed intake.

Probiotics are living organisms given to livestock that also need nutritional needs for growth and development in the digestive tract. Increased feed intake on treatment P2, P3 and P4 (Table 3) in this study may be due to reduced broiler requirements, as some nutrients are used by probiotics for their energy needs. According to Apajalahti *et al.* (2004), energy requirements for reproduction and bacterial growth in the gastrointestinal tract are mostly obtained from nutrients that are resistant to gastrointestinal attacks or absorbed very slowly, so that livestock can compete with bacteria for the utilization. Small intestinal bacterial may use 10 to 20% carbohydrates and amino acids that can also be explored by the livestock body.

Body weight gain, final body weight, and

Table 3. Feed Consumption, Body Weight Gain, Final Body Weight, and Feed Conversion at Broiler Age of 35 Days

Parameter	Probiotic (mL/day)				P-Value
	P1	P2	P3	P4	
Feed intake (g/head)	2.354	2.308	2.370	2.367	0.33
Body weight gain (g/head/day)	36.94 ^a	38.54 ^{ab}	40.43 ^b	40.20 ^b	0.01
Final body weight (g)	1,430 ^a	1,445 ^{ab}	1,567 ^b	1,554 ^b	0.05
Feed conversion	1.82 ^a	1.71 ^{ab}	1.67 ^b	1.68 ^b	0.01

^{a,b}Mean value on the same row with different superscripts shows significantly different ($P < 0.05$).

ration conversion on probiotic treatment (P2, P3, and P4) were better than P1 treatment (control). The results of this study were consistent with the assertion of (Alkhalf *et al.*, 2010), that probiotic supplementation showed a significant increase in body weight compared with the control group, at the same age. Further research results Cao *et al.* (2013), found that a broiler diet supplement with *Lactobacillus* strain significantly improved body weight gain and final body weight compared with controls. However, Bitterncourt *et al.* (2011) state that probiotics (containing bacteria *Lactobacillus acidophilus*, *Streptococcus faecium* and *Bifidobacterium bifidum*) have no significant effect on broiler performance. Similarly, the results of the study of Olmood *et al.* (2015), which provided probiotics through rations, drinking water, and spraying on litter did not significantly affect the performance of broiler growth.

Feed conversion in probiotic treatment (P2, P3, and P4) is better than the P1 (control). The increasing dose of probiotics in this studies tends to decrease the value of feed conversion. This shows that probiotics can improve feed efficiency in broiler. Treatment of P3 with a dose of 3 mL/day (1.7×10^8 CFU) is the best dose in providing an optimum response to the value of feed conversion. According to Huang *et al.*, (2004), the provision of *Lactobacillus*-based probiotics in high doses does not always result in better performance, since each probiotic strain will provide an optimum response at a given dose. Meanwhile, according to Mountzouris *et al.* (2010), there is no consistent conclusion to be drawn about the effect of the rate of probiotics on growth performance because of the contradictory results found in the literature, each probiotic strain will work optimally depending on the strain concentration of each tested probiotic Shim *et al.* (2010), probiotics given daily in livestock can be useful if they contain microorganisms 10^7 to 10^9 .

CONCLUSIONS

Treatment of *Lactobacillus* sp. probiotics has a significant effect on the villus height in the jejunum and ileum, the villus area in jejunum and ileum, the number of *Escherichia coli* and weight gain, final weight, and feed conversion. The best dose of probiotic treatment is P3 (3 mL/day) with a bacterial content of 2.9×10^8 CFU. *Lactobacillus* sp. which is used as a probiotic in this study provides a positive response to the histology of the small intestine, decreasing the

amount of *Escherichia coli* in broiler chicken manure and improves broiler performance.

REFERENCES

- Abdelbasset, M. and K. Djamila. 2008. Antimicrobial activity of autochthonous lactic acid bacteria isolated from Algerian traditional fermented milk "Raïb." Afr. J. Biotechnol. 7(16):2908-2914
- Adibmoradi, M., B. Navidshad, J. Seifdavati and M. Royan. 2006. Effect of Dietary Garlic Meal on Histological Structure of Small Intestine in Broiler Chickens. J. Poult. Sci. 43(4):378-383.
- Alkhalf, A., M. Alhaj and I. Al-homidan. 2010. Influence of probiotic supplementation on blood parameters and growth performance in broiler chickens. Saudi J. Biol. Sci. 17(3): 219-225.
- Alonso, M., N. Padola, A. Parma and P. Lucchesi. 2011. Enteropathogenic *Escherichia coli* contamination at different stages of the chicken slaughtering process. Poult. Sci. 90(11):2638-2641.
- Apajalahti, J., A. Kettunen and H. Graham. 2004. Characteristics of the gastrointestinal microbial communities, with special reference to the chicken. World J. Poult. Sci. 60(2):223-232.
- Awad, W., K. Ghareeb and J. Böhm. 2008. Intestinal Structure and Function of Broiler Chickens on Diets Supplemented with a Synbiotic Containing *Enterococcus faecium* and Oligosaccharides. Int. J. Mol. Sci. 9(11):2205-2216.
- Awad, W.A., J. Böhm, E. Razzazi-Fazeli, K. Ghareeb and J. Zentek. 2006. Effect of addition of a probiotic microorganism to broiler diets contaminated with deoxynivalenol on performance and histological alterations of intestinal villi of broiler chickens. Poult. Sci. 85(6): 974-979.
- Bhardwaj, A., G. Kaur, H. Gupta, S. Vij and R. Malik. 2011. Interspecies diversity, safety and probiotic potential of bacteriocinogenic *Enterococcus faecium* isolated from dairy food and human faeces. World J Microb Biotechnol 27(3):591-602
- Bitterncourt, L.C., C.C. Silva, P.D.S.R. da Garcia, DCZ Donato, R. Albuquerque and L.F. de Araújo. 2011. Influence of a probiotic on broiler performance. Rev. Bras. Zootec. 40(12):2739-2743.

- Cao, G.T., X.F. Zeng, A.G. Chen, L. Zhou, L. Zhang, Y.P. Xiao and C.M. Yang. 2013. Effects of a probiotic, *Enterococcus faecium*, on growth performance, intestinal morphology, immune response, and cecal microflora in broiler chickens challenged with *Escherichia coli* K88. *Poult. Sci.* 92(11):2949-2955.
- Caspary, W.F. 1992. Physiology and pathophysiology of intestinal absorption. *Am. J. Clin. Nutr.* 55, 299S-308S.
- Chichlowski, M., W.J. Croom, F.W. Edens, B.W. McBride, R. Qiu, C.C. Chiang, L.R. Daniel, G.B. Havenstein and M.D. Koci. 2007. Microarchitecture and spatial relationship between bacteria and ileal, cecal, and colonic epithelium in chicks fed a direct-fed microbial, PrimaLac, and salinomycin. *Poult. Sci.* 86(6):1121-1132.
- Coura, F.M., A.D. Soraia A. Diniz, M.X. Silva, T.L.M. Arcebismo, S. Minharro, A.C.F. Feitisa, A.P. Lage, T. Knobl, J.M.S. Mussi and M.B. Heinemann. 2017. Phylogenetic group of *Escherichia coli* isolates from broilers in Brazilian poultry slaughterhouse. *The Scientific World Journal*.
- Dalloul, R.A., H.S. Lillehoj, T.A. Shellem and J.A. Doerr. 2003. Enhanced mucosal immunity against *Eimeria acervulina* in broilers fed a *Lactobacillus*-based probiotic. *Poult. Sci.* 82(1): 62-66.
- Edelman, S., S. Leskelä, E. Ron, J. Apajalahti and T.K. Korhonen. 2003. In vitro adhesion of an avian pathogenic *Escherichia coli* O78 strain to surfaces of the chicken intestinal tract and to ileal mucus. *Vet. Microbiol.* 91(1): 41-56.
- Ferrer, R., J.M. Planas and M. Moretó. 1995. Cell apical surface area in enterocytes from chicken small and large intestine during development. *Poult. Sci.* 74(12):1995-2002.
- Fuller, R. 2008. Ecological Studies on the *Lactobacillus* Flora Associated with the Crop Epithelium of the Fowl. *J. Appl. Microbiol.* 36(1):131-139.
- Fuller, R. 1989. Probiotics in man and animal. *J. Appl. Bacteriol.* 66(5): 365-378.
- Hassan, H.M.A., A. F. Youssef, E. El-Daly, N.R. Abd el-Azeem R.E. Hassan and M.A. Mohamed. 2014. Performance, Caecum Bacterial Count and Ileum Histology of Broilers Fed Different Direct-Fed Microbials. *J. Poultry Science* 8(4): 106-114.
- Huang, M.K., Y.J. Choi, R. Houde, J.W. Lee, B. Lee and X. Zhao. 2004. Effects of *Lactobacilli* and an acidophilic fungus on the production performance and immune responses in broiler chickens. *Poult. Sci.* 83(5):788-795.
- Iji, P.A., A. Saki and D.R. Tivey. 2001. Body and intestinal growth of broiler chicks on a commercial starter diet. 1. Intestinal weight and mucosal development. *Br. Poult. Sci.* 42(4):505-513.
- Isolauri, E., Y. Sütas, P. Kankaanpää, H. Arvilommi and S. Salminen. 2001. Probiotics: effects on immunity. *Am. J. Clin. Nutr.* 73(2):444S-450S.

Effect of Lactobacillus sp. probiotics on intestinal histology

ORIGINALITY REPORT

23%

SIMILARITY INDEX

15%

INTERNET SOURCES

19%

PUBLICATIONS

6%

STUDENT PAPERS

PRIMARY SOURCES

1

jurnal.unsyiah.ac.id

Internet Source

1%

2

Submitted to Universitas Diponegoro

Student Paper

1%

3

Submitted to University of Northumbria at Newcastle

Student Paper

1%

4

docplayer.info

Internet Source

1%

5

ir.unilag.edu.ng

Internet Source

1%

6

Nisrina Nadhifah, Maria Ervina Masu, Mulyati, Rahardian Yudo Hartantyo, Anik Trihastuti, Slamet Widiyanto. "The effects of addition MarolisTM probiotics for broiler performance and meat quality (*Gallus gallus domesticus* Linnaeus, 1758)", AIP Publishing, 2020

Publication

1%

7

Submitted to Udayana University

Student Paper

1%

8	docshare.tips Internet Source	1 %
9	dspace.unza.zm Internet Source	1 %
10	ijpab.com Internet Source	1 %
11	Diniz, Y.S.. "Effects of N-acetylcysteine on sucrose-rich diet-induced hyperglycaemia, dyslipidemia and oxidative stress in rats", European Journal of Pharmacology, 20060814 Publication	<1 %
12	ebin.pub Internet Source	<1 %
13	ps.fass.org Internet Source	<1 %
14	P. A. Iji, J. G. Van Der Walt, T. S. Brand, E. A. Boomker, D. Booyse. " Development of the digestive tract in the ostrich () ", Archives of Animal Nutrition, 2003 Publication	<1 %
15	Rehman, H., C. Rosenkranz, J. Bohm, and J. Zentek. "Dietary Inulin Affects the Morphology but not the Sodium-Dependent Glucose and Glutamine Transport in the Jejunum of Broilers", Poultry Science, 2007. Publication	<1 %

16

garuda.kemdikbud.go.id

Internet Source

<1 %

17

www.bsmiab.org

Internet Source

<1 %

18

Chen G. Olnood, Sleman S.M. Beski, Mangan Choct, Paul A. Iji. "Novel probiotics: Their effects on growth performance, gut development, microbial community and activity of broiler chickens", *Animal Nutrition*, 2015

Publication

<1 %

19

Chun-Qi Gao, Hui-Qin Shi, Wen-Yan Xie, Li-Hong Zhao, Jian-Yun Zhang, Cheng Ji, Qiu-Gang Ma. "Dietary supplementation with acidifiers improves the growth performance, meat quality and intestinal health of broiler chickens", *Animal Nutrition*, 2021

Publication

<1 %

20

Monika Bogusławska-Tryk, Joanna Bogucka, Agata Dankowiakowska, Konrad Walasik. "SMALL INTESTINE MORPHOLOGY AND ILEAL BIOGENIC AMINES CONTENT IN BROILER CHICKENS FED DIETS SUPPLEMENTED WITH LIGNOCELLULOSE", *Livestock Science*, 2020

Publication

<1 %

21

S Sabil, F Maruddin, T Wahyuni, M Taufik. "Edible film characteristics at different casein

<1 %

22

cyberleninka.org

Internet Source

<1 %

23

Yuli Arif Tribudi, Arina Nurfianti. "EFEK PENAMBAHAN TEPUNG DAUN PEGAGAN (Centella asiatica) TERHADAP PERFORMA PRODUKSI PUYUH", JURNAL ILMIAH PETERNAKAN TERPADU, 2017

Publication

<1 %

24

ojs.uho.ac.id

Internet Source

<1 %

25

"Human Health", Springer Science and Business Media LLC, 1994

Publication

<1 %

26

H.M.A. Hassan, Amani W. Youssef, Eman F. El-Daly, Nafisa A. Abd El- Azeem, Eman R. Hassan, M.A. Mohamed. "Performance, Caecum Bacterial Count and Ileum Histology of Broilers Fed Different Direct-Fed Microbials", Asian Journal of Poultry Science, 2014

Publication

<1 %

27

Y. Yang. "Effects of dietary mannanoligosaccharide on growth performance, nutrient digestibility and gut

<1 %

development of broilers given different cereal-based diets", Journal of Animal Physiology and Animal Nutrition, 1/31/2008

Publication

28

Joanna Bogucka, Agata Dankowiakowska, Gabriela Elminowska-Wenda, Adrianna Sobolewska et al. "Performance and Small Intestine Morphology and Ultrastructure of Male Broilers Injected in Ovo with Bioactive Substances", Annals of Animal Science, 2017

Publication

<1 %

29

L. Zhang, G.T. Cao, X.F. Zeng, L. Zhou, P.R. Ferket, Y.P. Xiao, A.G. Chen, C.M. Yang. "Effects of Clostridium butyricum on growth performance, immune function, and cecal microflora in broiler chickens challenged with Escherichia coli K88", Poultry Science, 2014

Publication

<1 %

30

pt.scribd.com

Internet Source

<1 %

31

Khan, Sohail Hassan, and Javid Iqbal. "Recent advances in the role of organic acids in poultry nutrition", Journal of Applied Animal Research, 2015.

Publication

<1 %

32

S. VANDEPLAS, R. DUBOIS DAUPHIN, Y. BECKERS, P. THONART, A. THÉWIS. "Salmonella in Chicken: Current and

<1 %

Developing Strategies To Reduce Contamination at Farm Level", Journal of Food Protection, 2010

Publication

33

Submitted to Tshwane University of Technology

Student Paper

<1 %

34

scialert.net

Internet Source

<1 %

35

www.hindawi.com

Internet Source

<1 %

36

zoo-unn.org

Internet Source

<1 %

37

S Purwanti, L Agustina, Jamilah, JA Syamsu, R D Putra. " Histology of the liver and small intestine broiler using phytobiotic in the ration infected ", IOP Conference Series: Earth and Environmental Science, 2019

Publication

<1 %

38

ijas.iaurasht.ac.ir

Internet Source

<1 %

39

K. Lokaewmanee, K. Yamauchi, N. Thongwittaya. "Effects of fermented plant product on growth performance, some blood variables, carcase characteristics, and intestinal histology in broilers", British Poultry Science, 2012

<1 %

40

Nkukwana, T.T., V. Muchenje, P.J. Masika, and B. Mushonga. "Intestinal morphology, digestive organ size and digesta pH of broiler chickens fed diets supplemented with or without *Moringa oleifera* leaf meal", South African Journal of Animal Science, 2015.

Publication

<1 %

41

Rouhollah Motafakkerazad, Vahideh Soltani-Elired, Sarieh Tarigholizadeh, Morteza Kosari-Nasab. "The Accumulation of Essential Oils In Organ Culture of *Acinos Graveolens* Via Methyl Jasmonate And Salicylic Acid Exertion", Research Square Platform LLC, 2021

Publication

<1 %

42

"Lactic Acid Bacteria", Springer Nature, 2014

Publication

<1 %

43

A. Rebole. "Effects of inulin and enzyme complex, individually or in combination, on growth performance, intestinal microflora, cecal fermentation characteristics, and jejunal histomorphology in broiler chickens fed a wheat- and barley-based diet", Poultry Science, 02/01/2010

Publication

<1 %

44

Ashraf, S., H. Zaneb, M. S. Yousaf, A. Ijaz, M. U. Sohail, S. Muti, M. M. Usman, S. Ijaz, and H. Rehman. "Effect of dietary supplementation

<1 %

of prebiotics and probiotics on intestinal microarchitecture in broilers reared under cyclic heat stress", Journal of Animal Physiology and Animal Nutrition, 2013.

Publication

45

K. Yamauchi, T. Buwjoom, K. Koge, T. Ebashi. "Histological alterations of the intestinal villi and epithelial cells in chickens fed dietary sugar cane extract", British Poultry Science, 2007

Publication

46

Kyung-Woo Lee, Ji-Suk Kim, Sung-Taek Oh, Chang-Won Kang, Byoung-Ki An. "Effects of Dietary Sanguinarine on Growth Performance, Relative Organ Weight, Cecal Microflora, Serum Cholesterol Level and Meat Quality in Broiler Chickens", The Journal of Poultry Science, 2015

Publication

47

M. Manafi, M. Hedayati, S. Khalaji. "Effectiveness of Phytogenic Feed Additive as Alternative to Bacitracin Methylene Disalicylate on Hematological Parameters, Intestinal Histomorphology and Microbial Population and Production Performance of Japanese Quails", Asian-Australasian Journal of Animal Sciences, 2016

Publication

<1 %

<1 %

<1 %

- | | | |
|----|---------------------------------------------------------------------------------------------------------------------------------------------------------------------------------------------------------------------------------------------------------------|------|
| 48 | Rine Christopher Reuben, Shovon Lal Sarkar, Pravas Chandra Roy, Azraf Anwar, M. Anwar Hossain, Iqbal Kabir Jahid. "Prebiotics, probiotics and postbiotics for sustainable poultry production", World's Poultry Science Journal, 2021
Publication | <1 % |
| 49 | S. Wang, Q. Peng, H.M. Jia, X.F. Zeng, J.L. Zhu, C.L. Hou, X.T. Liu, F.J. Yang, S.Y. Qiao. "Prevention of Escherichia coli infection in broiler chickens with Lactobacillus plantarum B1", Poultry Science, 2017
Publication | <1 % |
| 50 | dalspace.library.dal.ca
Internet Source | <1 % |
| 51 | "Diseases of Poultry", Wiley, 2013
Publication | <1 % |
| 52 | Inês Rodrigues, Mingan Choct. "The foregut and its manipulation via feeding practices in the chicken", Poultry Science, 2018
Publication | <1 % |
| 53 | Kaiwen Bai, Qiang Huang, Jingfei Zhang, Jintian He, Lili Zhang, Tian Wang. "Supplemental effects of probiotic Bacillus subtilis fmbj on growth performance, antioxidant capacity, and meat quality of broiler chickens", Poultry Science, 2017
Publication | <1 % |

54 "Direct-Fed Microbials and Prebiotics for Animals", Springer Science and Business Media LLC, 2012 <1 %
Publication

55 "Probiotics and Prebiotics in Animal Health and Food Safety", Springer Science and Business Media LLC, 2018 <1 %
Publication

56 Imen Trabelsi, Naourez Ktari, Sirine Ben Slima, Kamel Bouchaala, Riadh Ben Salah. "Effects of supplementation with L. plantarum TN8 encapsulated in alginate-chitosan in broiler chickens", International Journal of Biological Macromolecules, 2016 <1 %
Publication

57 Paul A Iji, Kwazi Khumalo, Stephen Slippers, Robert M Gous. "Intestinal function and body growth of broiler chickens on maize-based diets supplemented with mimosa tannins and a microbial enzyme", Journal of the Science of Food and Agriculture, 2004 <1 %
Publication

58 X. Sun, A. McElroy, K.E. Webb, A.E. Sefton, C. Novak. "Broiler performance and intestinal alterations when fed drug-free diets", Poultry Science, 2005 <1 %
Publication

Exclude quotes Off

Exclude matches Off

Exclude bibliography On